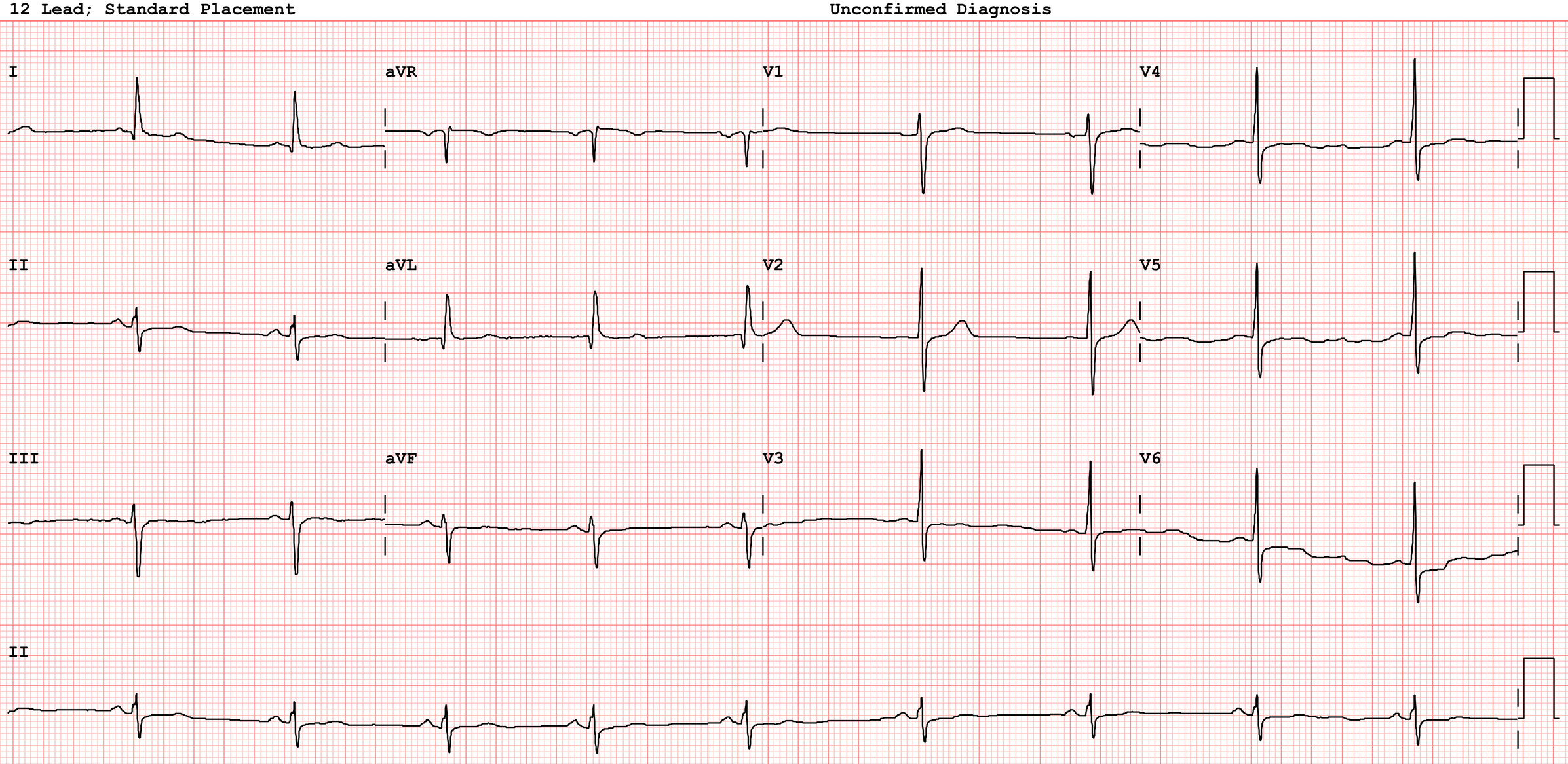
VANGANAM GIRIDHAR 29/08/2024 11:23:37

50 Years Male SRINIVASA HEART CENTRE,HNK,WGL.

Rate	57	. SINUS RHYTHM.....normal P axis, V-rate 50- 99
RR	1053	. POSTERIOR INFARCT, OLD.....prom R T, V1-V3 or Q >40mS, V7-V9
PR	141	. ABNORMAL LATERAL Q WAVES.....Q >35mS, V5 V6 I aVL
QRSD	107	. BORDERLINE ST DEPRESSION, ANTEROLATERAL LEADS.....ST <-0.07mV, I aVL V2-V6
QT	394	. BASELINE WANDER IN LEAD(S) V6
QTcB	384	
QTcF	387	
--AXIS--		
P	66	
QRS	5	
T	25	

- ABNORMAL ECG -

12 Lead; Standard Placement Unconfirmed Diagnosis



Device: Speed: 25 mm/sec Limb: 10 mm/mV Chest: 10.0 mm/mV F 60~ 0.15-150 Hz 100B CL P?